

© 2011 Red Flower Publication Pvt. Ltd.



www.rfppl.com

Dental identification case

Balwant Rai

Space dentistry, KSU, USA Head forensic odontology, JBR research group. Email: raibalwant29@gmail.com

ABSTRACT

Dental identification is significant in medico-legal cases. This paper review dental identification report.

Key words: Dental identification, medico-legal

Assessment

Direction given by - Judge Direction given to- Balwant Rai, DDS, MS Antemoterm data collected from- Dentist ID no-I

Direction given by - Judge

Assassement by Balwant Rai (Forensic Odontologist)

Direction given to- Balwant Rai, DDS, MS Antemoterm data collected from- Dentist ID no-I

Material and methods

The intra-oral radiograph of first premolar to first molar region mandible showing filling (Radiopaque) . Charting done and intergrated into Interpol forms 1 and Win ID 2 (enclosed with report) as guided by AFSO 3 .

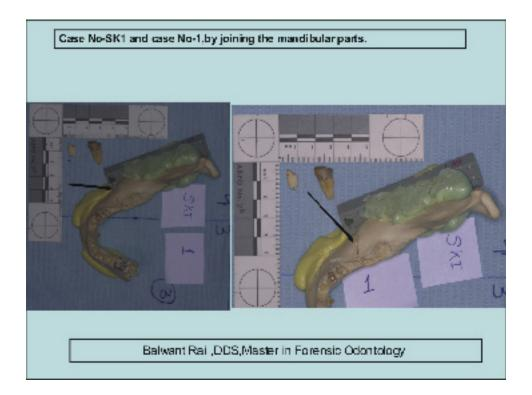

Correspondening author. *Head Forensic Odontology, JBR Research Group.*